# Proposal of a minimally invasive technique for acute periapical lesion drainage: a case report and clinical strategy

Miriam Graziele **MAGRO**<sup>1</sup> Milton Carlos **KUGA**<sup>2</sup> Renan Roberto da **COSTA**<sup>3</sup> Ana Carolina **VENÇÃO**<sup>4</sup> Rodrigo Ricci **VIVAN**<sup>5</sup>

DOI: http://dx.doi.org/10.14436/2358-2545.6.3.026-032.oar

#### ABSTRACT

Acute periapical lesion is caused by infection of the root canal of the tooth and is characterized by presence of purulent inflammatory exudate in periradicular tissues. It is localized intra and/or extraorally and in some clinical cases there is a need for surgical drainage, which can cause discomfort to the patient. This case report describes a minimally invasive technique for acute periapical lesion drainage using a modified tracheal aspiration probe connected to endodontic aspirators to treat a right maxillary lateral incisor. The technique provides a surgical drainage painless to patient and reduces the risk of spreading infection. After the coronal access of the tooth involved, detoxification and debridement of the root canal, a small incision was performed in palatal mucosa and immediately a modified bronchial aspiration probe was used to aspirate the purulent exudate. In sequence, after remission of the acute signs and symptoms, a surgery with simultaneous root canal filling was performed, using an epoxy-based sealer associated with lateral condensation. The follow-up was for 6 months, through clinical and radiographic analysis and it showed satisfactory bone healing and clinical evolution.

Keywords: Abscess. Cyst. Endodontics. Infection. Surgery.

How to cite this article: Magro MG, Kuga MC, Costa RR, Venção AC, Vivan RR. Proposal of a minimally invasive technique for acute periapical lesion drainage: a case report and clinical strategies. Dental Press Endod. 2016 Sept-Dec;6(3):26-32. DOI: http://dx.doi.org/10.14436/2358-2545.6.3.026-032.oar

<sup>1</sup>Professor of Endodontics at University of Marília.

<sup>2</sup>Adjunct Professor of the Dental School of Araraquara - UNESP.

<sup>3</sup>Resident in Oral Surgery, Dental School of Araraquara - UNESP.

<sup>4</sup>Coordinator of the Post Graduation Course of Endodontics, Faculdade Redentor - Unidade São José do Rio Preto.

<sup>5</sup>PhD Professor of the Dental School of Bauru - USP.

» The authors report no commercial, proprietary or financial interest in the products or companies described in this article.

» Patients displayed in this article previously approved the use of their facial and intraoral photographs.

Submitted: June 28, 2016. Revised and accepted: August 25, 2016.

Contact address: Milton Carlos Kuga Faculdade de Odontologia de Araraquara, Univ. Estadual Paulista, Rua Humaitá, 1680, Araraquara, SP - CEP: 14.801-903, Brasil E-mail: miltoncarloskuga@hotmail.com

### Introduction

Acute periapical abscess is the most frequent manifestation of dental abscess and is caused by root canal infection, usually dominated by anaerobic bacteria.<sup>1</sup> In according to the evolution of the case, based on their clinical signs and symptoms, it can be classified into periapical, intraosseous or submucosal/ subcutaneous, but there are difficulties in establishing clinical parameters for each phase, allowing the use of a single local and systemic treatment protocol.<sup>2,3</sup>

In some clinical cases, such as when the acute periapical abscess occurs after the root canal filling, it is necessary to drain purulent inflammatory exudate for decompression of the associated increased periradicular tissue pressure and provides pain relief.<sup>4</sup> Incision with scalpel blades and local compression are usually recommended to acute apical abscess drainage, but this technique is painful and causes the spread of exudate inflammatory to the surrounding tissues.<sup>5</sup>

To avoid these drawbacks, it was proposed to use a needle aspiration as alternative to incision and drainage.<sup>6</sup> However, in many cases the aspiration is difficult due to obstruction of the needle by inflammatory exudate.<sup>3,7</sup> On the other hand, it has been used in medicine a micro-sampling probe for aspiration to collect bronchial fluids, with clinical minimally invasive procedures.<sup>8,9</sup>

Thus, a tracheal aspiration probe can be used to acute periapical lesions drainage inserted into a small incision in alveolar mucosa or skin. But, this technique has limitations, such as difficulty of drainage and/or aspiration of viscous purulent exudate.<sup>10</sup> A method to increase this technique is to use negative pressure in aspiration.<sup>11,12</sup>

Conventional endodontic treatment using calcium hydroxide as intracanal dressing provides complete healing in 73.8% of the periapical cysts cases.<sup>13</sup> However, in larger periapical lesions may require additional treatment protocols to aid in regression, such as buccal aspiration decompression.<sup>14</sup> In cases where it is impossible to follow-up the patient or in frequent reagudization situations is recommended the surgical treatment, it may be necessary prior aspiration of the contents of the periapical lesion.<sup>15-17</sup>

Therefore, the aim of this case report is to present a minimally invasive technique for acute periapical lesion drainage, using a modified tracheal aspiration probe under negative pressure and their subsequent resolution by apical lesion enucleation surgery associated with simultaneous root canal filling.

# **Case report**

A 32 year-old man was refereed for emergency endodontic treatment of right maxillary lateral incisor. The patient reported a history of accidental trauma (subluxation) for over 5 years, pulp necrosis and previous endodontic treatment. After 4 years, there was pain and swelling in palatal mucosa near the traumatized teeth. During emergency appointment, the clinician detected local edema and a large periradicular lesion on radiographic analysis.

Immediately, the clinician performed the root canal filling removal using xylol, Gates-Glidden burs and K-files. Due to the continuous purulent exudate intracanal drainage, the tooth was kept open and the patient received a referral to the Restorative Dentistry Department, Araraquara Dental School, Araraquara, Brazil, for evaluation and endodontic and surgical treatment.

In the first appointment, the patient still reported spontaneous pain and the swelling was present. In panoramic radiograph was observed a large periapical lesion in the right maxillary lateral incisor region (Fig 1A). The right maxillary lateral incisor had a large periradicular radiolucency, open apex due to the apical reabsorption and gutta-percha point beyond the root apex, as shown in periapical radiograph (Fig 1B). The root canal was irrigated with 2.5% sodium hypochlorite gel (Ultracid; Ultradend, Salt Lake, UT, USA) and instrumented manually with a #80 K-file (Maillefer, Baillagues, Switzerland). After local anesthesia, an aspiration was performed using a Gauge 25 hypodermic needle to identify the ideal localization for drainage and the content of the lesion (Fig 1C). However, there was still a continuous exudate drainage through the root canal, being impossible to place an intracanal dressing and/or temporary restoration (Fig 1D).

The area of the swelling was delineated and a small incision (5 mm) was made using a #15 scalpel blade (BD, São Paulo, SP, Brazil) into palatal mucosa (Figure 2A and 2B). In sequence, a #18 tracheal aspiration probe (Embramed, São Paulo, SP, Brazil) was

attached to the endodontic aspiration tip, previously connected to vacuum suction device (Ciclone; Dabi Atlante, Ribeirão Preto, SP, Brazil) and inserted in the swelling through the palatal incision (Fig 2C and 2D). The tracheal aspiration probe was left in place for 10 minutes under constant negative pressure. No local suture or drain was maintained in local after the purulent exudate drainage.

After 7 days, there was a regression of swelling (Fig 3A). At this time, since the continuous exudate drainage through the root canal was impossible to be controlled, the option was for endodontic surgery technique with simultaneous root canal filling, by buccal access (Fig 3B). The surgical area access was performed by intrasulcular and two vertical incisions and partial thickness gingival flap, as described by Magro et al.<sup>18</sup>

After the flap elevation, the alveolar bone was partially perforated with buccal surface exposition of the cyst-like periapical lesion membrane (Fig 3C). The osteotomy was performed with conventional bur under copious saline irrigation (Fig 3D). The periapical lesion was initially removed with a Luccas B5 curette (Golgran, São Caetano do Sul, SP, Brazil) and finished with McCall 17-18 curette (Golgran, São Caetano do Sul, SP, Brazil) (Fig 3E). After these procedures, the periapical lesion was removed from bone cavity and the lesion excised sent for histopathological analysis (Fig 3F).

In sequence, the tooth was isolated with rubber dam and metal clamp, and root canal re-instrumented at F5 instrument (ProTaper; Maillefer, Ballaigues, Stwitzerland), 1 mm beyond the root apex, irrigated with 2% chlorhexidine digluconate gel (Biodinâmica,

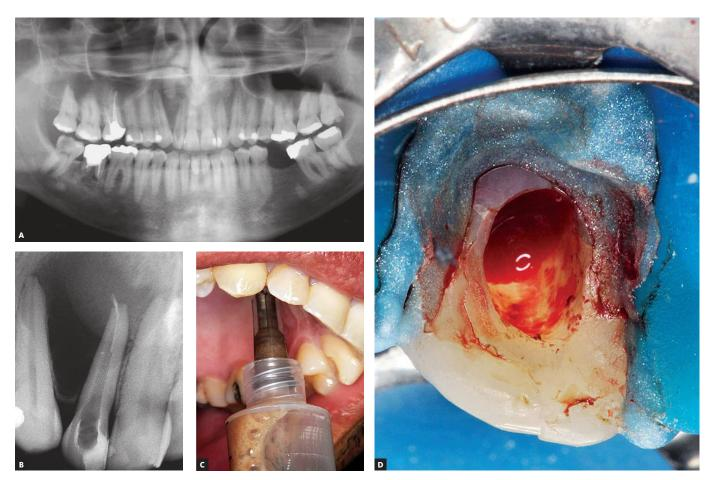

Figure 1. A) Large periapical lesion in maxillary right lateral incisor region observed in panoramic radiograph. B) Open apex and gutta-percha point beyond the root apex. C) Local aspiration using Gauge 25 hypodermic needle. D) Continuous exudate drainage through the root canal.

Ibiporã, PR, Brazil) and dried with paper point (Tanari, Manaus, AM, Brazil). A ProTaper F5 guttapercha point was inserted in root canal, beyond the root apex (Fig 4A). Thus, the root canal filling was performed using AH Plus sealer (Dentsply DeTrey GmbH, Konstanz, Germany) and gutta-percha point (Dentsply, Petrópolis, RJ, Brazil), by lateral condensation technique (Fig 4B).

A radiographic image was performed immediately after to evaluate the quality of root canal filling (Fig 4C). The flap was sutured and 1 week after patient returned for suture removal and a new radiographic image was taken (Fig 4D). A follow-up of 3 months after the surgery was performed and no clinical changes were observed at alveolar and/or gingival mucosa and functional tooth, nor the presence of periodontal pockets (Fig 4E). Another radiographic image was taken in 6 months, and revealed an increase of local radiopacity (Fig 4F).

#### **Discussion**

This case report describes a proposal of a minimally invasive technique for acute periapical lesion drainage using a modified tracheal aspiration probe connected to a negative pressure device and, in sequence, describes the clinical solution by apical lesion enucleation with endodontic surgery by simultaneous root canal filling technique.

This technique has advantages when compared to the traditional method which recommend the incision and drainage of the area.<sup>19</sup> In this technique, the soft tissue swelling is dissected and all areas of the abscess cavity are explored to disrupted and evacuate the purulent exudate, but it is a painful procedure for the patient.<sup>1,3</sup>

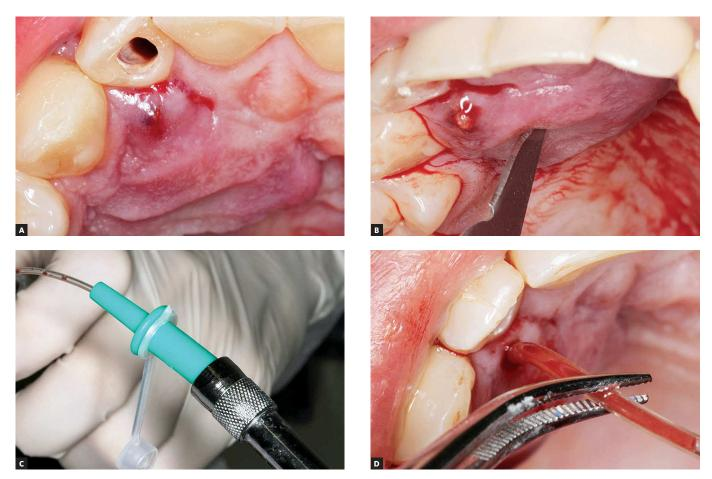

Figure 2. A) Swelling in palatal mucosa. B) Incision. C) #18 tracheal aspiration probe attached to the endodontic aspiration tip. D) Tracheal aspiration probe inserted into swelling.

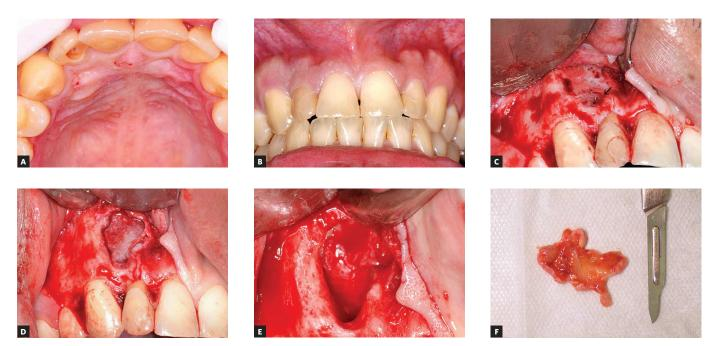

Figure 3. A) Clinical case after 7 days. B) Buccal access. C) Elevation flap and buccal surface exposition of the cyst-like periapical lesion membrane.
D) Osteotomy. E) Surgical site. F) Cyst-like periapical lesion membrane excised.

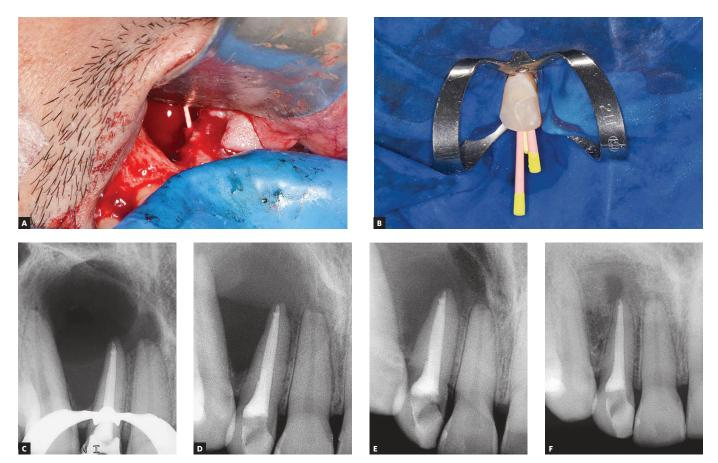

Figure 4. A) Master gutta-percha point beyond root apex. B) Gutta-percha lateral condensation. C) Root canal filling immediate final radiograph. D) Radiographic image after one-week. E) Radiographic image after 3 months. F) Radiographic image after 6 months.

However, in the technique proposal with vacuum negative pressure aspiration, the drainage is painless and it is necessary only a small incision. Additionally, this procedure facilitates local tissue healing because may enhance angiogenesis and collagen synthesis in wounds, restoring the extracellular matrix.<sup>20</sup> The purulent exudate diffusion limitation in oral cavity and/or to other locations is another advantage of this technique, preventing the infection to spread.<sup>21</sup>

Endodontic surgery with simultaneous root canal filling is indicated when there is constant drainage of purulent exudate to root canal, as occurred in the present clinical case.<sup>16</sup> This technique shows high clinical success index.<sup>22</sup> The technical principles following during all surgical procedures were similar to those described by Magro et al.<sup>18</sup> Partial thickness gingival flap was chosen to avoid damage to the marginal gingival tissue and provide adequate access to surgical area.<sup>16,18,22</sup>

Osteotomies created with piezoelectric device shows greater osteocyte viability and reduce cell death, as well as, the bone grafts harvest demonstrate greater short-term cell viability than those showed by a bur.<sup>23</sup> However, the choice to osteotomy with bur and saline irrigation was due to bone destruction previously presented, not requiring more invasive devices for cortical bone removal.

The root canal instrumentation and irrigation were performed as described by Kuga et al.<sup>24</sup> In root canal filling, an epoxy-based sealer (AH Plus) was chosen, due to its good physic-chemical properties, mainly in a surgical situation.<sup>25</sup> The case outcome after 6 months did not presented changes in periodontal probing depth, gingival recession, height of the interproximal mesial and distal papilla, and revealed slowly radiolucent periradicular image reduction, according to parameters described by Lui et al.<sup>26</sup>

Therefore, the use of tracheal aspiration probe attached to endodontic aspiration tip previously connected to vacuum suction device is a good alternative to a minimally invasive technique for acute periapical lesion drainage, being possible early regression of swelling and allowing the endodontic surgical complementation.

# Conclusion

The tracheal aspiration probe associated with negative pressure is an adequate and minimally invasive technique for acute periapical lesion drainage, enabling early endodontic surgical intervention.

#### References

- Siqueira-Jr JF, Rôças IN. Microbiology and treatment of acute apical abscesses. Clin Microbiol Rev. 2013 Apr;26(2):255-73.
- McClannahan SB, Baisden MK, Bowles WR. Endodontic diagnostic terminology update. Northwest Dent. 2011 Sept-Oct;90(5):25-7.
- Matthews DC, Sutherland S, Basrani B. Emergency management of acute apical abscesses in the permanent dentition: a systematic review of the literature. J Can Dent Assoc. 2003 Nov;69(10):660.
- Jayakodi H, Kailasam S, Kumaravadivel K, Thangavelu B, Mathew S. Clinical and pharmacological management of endodontic flare-up. J Pharm Bioallied Sci. 2012 Aug;4(Suppl 2):S294-8.
- Dahlén G. Microbiology and treatment of dental abscesses and periodontal-endodontic lesions. Periodontol 2000. 2002;28:206-39.
- Simon JH, Warden JC, Bascom LK. Needle aspiration: an alternative to incision and drainage. Gen Dent. 1995 Jan-Feb;43(1):42-5.
- Walser EM, Nealon WH, Marroquin S, Raza S, Hernandez JA, Vasek J. Sterile fluid collections in acute pancreatitis: catheter drainage versus simple aspiration. Cardiovasc Intervent Radiol. 2006 Jan-Feb;29(1):102-7.
- Hasegawa A, Sato T, Hoshikawa Y, Ishida N, Tanda N, Kawamura Y, Kondo T, Takahashi N, et al. Detection and identification of oral anaerobes in intraoperative bronchial fluids of patients with pulmonary carcinoma. Microbiol Immunol. 2014 July;58(7):375-81.
- Colt HG, Davoudi M, Murgu S. Scientific evidence and principles for the use of endobronchial ultrasound and transbronchial needle aspiration. Expert Rev Med Devices. 2011 July;8(4):493-513.
- 10. Patterson SS. Endodontic therapy: use of a polyethylene tube and stint for drainage. J Am Dent Assoc. 1964;69:710-4.
- Brahmbhatt A, Hall ND, Bradley WP. Severe hypotension related to high negative pressure suction drainage on a thoracic epidural drain during multilevel spinal fixation. A A Case Rep. 2013 Nov 15;1(4):62-3.
- Fujiwara T, Nishimoto S, Ishise H, Sotsuka Y, Kawai K, Fukuda K, et al. Influence of continuous or intermittent negative pressure on bacterial proliferation potency in vitro. J Plast Surg Hand Surg. 2013 Jun;47(3):180-4.
- Caliskan MK. Prognosis of large cyst-like periapical lesions following nonsurgical root canal treatment: a clinical review. Int Endod J. 2004 Jun;37(6):408-16.
- Thomas K, T PD, Simon EP. Management of large periapical cystic lesion by aspiration and nonsurgical endodontic therapy using calcium hydroxide paste. J Contemp Dent Pract. 2012 Nov 1;13(6):897-901.

- Sousa NG, Cardoso CR, Silva JS, Kuga MC, Tanomaru-Filho M, Faria G. Association of matrix metalloproteinase inducer (EMMPRIN) with the expression of matrix metalloproteinases-1, -2 and -9 during periapical lesion development. Arch Oral Biol. 2014 Sept;59(9):944-53.
- Lieblich SE. Endodontic surgery. Dent Clin North Am. 2012 Jan;56(1):121-32.
- Marçal JR, Samuel RO, Fernandes D, Araujo MS, Napimoga MH, Pereira SA, et al. T-helper cell type 17/regulatory T-cell immunoregulatory balance in human radicular cysts and periapical granulomas. J Endod. 2010 Jun;36(6):995-9.
- Magro MG, Venção AC, Kuga MC, Belizário LG, Tonetto MR, Jordão-Basso KC, et al. A new calcium silicate-based material (Biodentine) for filling radicular perforation in an endodonticperiodontal lesion: a case report. Sci J Dent. 2014;1:42-5.
- Opitz D, Camerer C, Camerer DM, Raguse JD, Menneking H, Hoffmeister B, et al. Incidence and management of severe odontogenic infections-A retrospective analysis from 2004 to 2011. J Craniomaxillofac . 2015;43:285-9.
- Jeong HS, Lee BH, Lee HK, Kim HS, Moon MS, Suh IS. Negative pressure wound therapy of chronically infected wounds using 1% acetic acid irrigation. Arch Plast Surg 2015;42:59-67.
- Moghimi M, Baart JA, Karagozoglu KH, Forouzanfar T. Spread of odontogenic infections: a retrospective analysis and review of the literature. Quintessence Int. 2013 Apr;44(4):351-61.
- Rud J, Andreasen JO. Operative procedures in periapical surgery with contemporaneous root filling. Int J Oral Surg. 1972;1(6):297-310.
- Mouraret S, Houschyar KS, Hunter DJ, Smith AA, Jew OS, Girod S, et al. Cell viability after osteotomy and bone harvesting: comparison of piezoelectric surgery and conventional bur. Int J Oral Maxillofac Surg. 2014 Aug;43(8):966-71.
- Kuga MC, Tanomaru-Filho M, Bramante CM, Nishiyama CK. Cirurgia parendodôntica com obturação simultânea dos canais radiculares. Rev Assoc Paul Cir Dent. 1992;46:817-20.
- 25. Aranda-Garcia AJ, Kuga MC, Vitorino KR, Chávez-Andrade GM, Duarte MA, Bonetti-Filho I, et al. Effect of the root canal final rinse protocols on the debris and smear layer removal and on the pushout strength of an epoxy-based sealer. Microsc Res Tech. 2013 May;76(5):533-7.
- Lui JN, Khin MM, Krishnaswamy G, Chen NN. Prognostic factors relating to the outcome of endodontic microsurgery. J Endod. 2014 Aug;40(8):1071-6.